ELSEVIER

Contents lists available at ScienceDirect

Journal of Vascular Nursing

journal homepage: www.sciencedirect.com/journal/journal-of-vascular-nursing

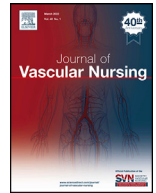

Vascular outcomes of early deflation of radial artery band following coronary angiography: A controlled clinical trial

Marjan Karami Kheirabad^a, Zinat Mohebbi^{b,*}, Majid Najafi Kalyani^b, Javad Kojuri^c^a Student Research Committee, School of Nursing and Midwifery, Shiraz University of Medical Sciences, Shiraz, Iran^b Department of Medical Surgical Nursing, School of Nursing and Midwifery, Shiraz University of Medical Sciences, Shiraz, Iran^c Department of Cardiology, School of Medicine, Shiraz University of Medical Sciences, Shiraz, Iran

The present study aimed to investigate the effect of early deflation of the transradial (TR) band on the vascular outcomes of patients who have undergone coronary angiography through transradial access (TRA).

The present controlled clinical trial included all patients who had undergone elective coronary angiography through TRA. The participants ($n=70$) met the inclusion criteria and were selected using convenient sampling. Then, they were randomly assigned to the intervention and control groups, using block randomization. Data collection tools included a questionnaire on demographic and related clinical data, including the history of diabetes, hypertension, hypercholesterolemia, heart failure and vascular disease, and the checklist of post-angiographic complications, including duration of the procedure, systolic and diastolic blood pressures measured before and after the procedure, and assessments of radial artery occlusion (RAO), hematoma and pain.

The intervention group had their TR band on the artery for 1.5 hours after the procedure. Then, the cuff of the band was deflated at a speed of 5 cc every 15 minutes, using a syringe. However, the TR band was kept in place for 2 hours in the control group, followed by the deflation with the same speed. The pressure application time was recorded in both groups from the removal of sheaths until complete hemostasis.

The patients with early deflation of the TR band experienced less pain compared to those with typical deflation ($P=0.003$). However, the variables of hematoma development ($P=0.062$) and RAO ($P=0.371$) were not significantly different between the patients with typical and early deflation of the TR band.

The present study concluded that the patients with early deflation of the TR band experienced less pain compared to those with typical deflation. Therefore, deflating the TR band after cardiac angiography at 1.5 hours has similar efficacy and safety compare to 2 hours and associated with less reported pain score.

© 2023 Published by Elsevier Inc. on behalf of Society for Vascular Nursing, Inc.

Introduction

In the past decades, cardiovascular diseases (CVD) have been increasing considerably in prevalence, so that they are one of the leading causes of mortality in most countries¹. There are various invasive and non-invasive diagnostics for coronary artery disease (CAD); however, cardiac catheterization, commonly referred to as coronary angiography, is still the gold standard for investigating CADs. According to evidence, more than 2 million cases of diagnostic or interventional coronary catheterizations are performed an-

nually in the United States², while about 16,000–18,000 cases of coronary angiography are performed in Iran every year³.

Cardiac catheterization one of the best and most definitive diagnostic modalities for CADs⁴. The procedure can be performed using transradial access (TRA) or transfemoral access (TFA). Despite the relatively large diameter of the femoral artery, cardiac catheterization through TFA is associated with vascular complications in more than 5% of the cases and increased mortality⁵. In addition to these potential risks, it causes several movement limitations for the patient.

Nowadays, the preferred method for coronary angiography is TRA and compared to TFA, TRA has been associated with more convenience, lower costs, fewer vascular complications and bleeding risks, and lower mortality⁶. According to estimates, the forearm technique is currently used in 22% of all coronary surgeries per-

* Corresponding author.

E-mail address: mohebbi04@yahoo.com (Z. Mohebbi).

Declaration of Competing Interest

The authors declare that they have no competing interests.

Acknowledgment

The present paper was based on a thesis entitled "Effect of Early Deflation of Radial Artery Band on Vascular Outcomes of Patients Undergoing Coronary Angiography through Radial Artery at Al-Zahra Heart Hospital, Shiraz, 2020-2022" with the research code of 19607 for MSc of Intensive Adult Care Nursing. Moreover, we would like to thank the support and cooperation of the healthcare providers working in the Al-Zahra Educational Heart Hospital, Shiraz, Iran, as well as the Research Vice President of the Shiraz University of Medical Sciences. The authors would like to thank Shiraz University of Medical Sciences, Shiraz, Iran and also Center for Development of Clinical Research of Nemazee Hospital and Dr. Nasrin Shokrpour for editorial assistance.

References

- Sedghi M, Hashemi SM, Khosravi A, Riazat AR, Rezayatmand MR, Sabetjoo V, et al. Evaluation of the coronary angiography results in patients referred to cardiac centers in Isfahan City, Iran. *J Isfahan Med Sch*. 2017;35(417):1–6.
- Bikmoradi A, Roshanaei G, Moradkhani S, Fatahi A. Impact of inhalation aromatherapy with damask rose on anxiety of patients undergoing coronary angiography: A single-blind randomized controlled clinical trial. *Avicenna J Nurs Midwif Care*. 2020;28(2):93–102.
- Atashdehghan N, Meraji M, Jamali J, Yousefi M, Fazaeli S. Comparison of the quality of informed consent in angiography patients in selected hospitals in mashhad from the perspective of patients and physicians. *J Paramed Sci Rehabil*. 2021;10(1):58–70.
- Nohara AM, Kallmes DF. Transradial cerebral angiography: technique and outcomes. *Am J Neuroradiol*. 2003;24(6):1247–1250.
- Tanaka A, Node K. Prediction of stroke after cardiac catheterization: no reason, no stroke. *J Atheroscler Thromb*. 2018;25(3):221–223.
- Anjum I, Khan MA, Aadil M, Faraz A, Farooqui M, Hashmi A. Transradial vs. transfemoral approach in cardiac catheterization: a literature review. *Cureus*. 2017;9(6):12.
- Dangoisse V, Guédès A, Chenu P, Hanet C, Albert C, Robin V, et al. Usefulness of a gentle and short hemostasis using the transradial band device after transradial access for percutaneous coronary angiography and interventions to reduce the radial artery occlusion rate (from the prospective and randomized CRASOC I, II, and III studies). *Am J Cardiol*. 2017;120(3):374–379.
- Roussanov O, Wilson SJ, Katherine Henley F, Greta Estacio F, Judith Hill F, Dogan B, et al. Cost-effectiveness of the radial versus femoral artery approach to diagnostic cardiac catheterization. *J Invasive Cardiol*. 2008;19(8).
- Lo TS, Nolan J, Fountzopoulos E, Behan M, Butler R, Hetherington SL, et al. Radial artery anomaly and its influence on transradial coronary procedural outcome. *Heart*. 2009;95(5):410–415.
- Franchi E, Marino P, Biondi-Zoccali GG, De Luca G, Vassanelli C, Agostoni P. Transradial versus transfemoral approach for percutaneous coronary procedures. *Curr Cardiol Rep*. 2009;11(5):391–397.
- Fagih B, Beaudry Y. Pseudoaneurysm: a late complication of the transradial approach after coronary angiography. *J Invasive Cardiol*. 2000;12(4):216–217.
- Aydikos G, Karatasakis A, Tsoumeleas A, Lazaris E, Ziakas A, Koutouzis M. Radial artery occlusion after transradial coronary catheterization. *Cardiovasc Diagn Ther*. 2017;7(3):305.
- Petroglou D, Didagelos M, Chalikiass G, Tziakas D, Tsigkas G, Hahalas G, et al. Manual versus mechanical compression of the radial artery after transradial coronary angiography: the MEMORY multicenter randomized trial. *JACC: Cardiovasc Interv*. 2018;11(11):1050–1058.
- Roghani F, Tajik MN, Khosravi A. Compare complication of classic versus patent hemostasis in transradial coronary angiography. *Adv Biomed Res*. 2017;6.
- Aminian A, Saito S, Takahashi A, Bernat I, Jobe RL, Kajiya T, et al. Impact of sheath size and hemostasis time on radial artery patency after transradial coronary angiography and intervention in Japanese and non-Japanese patients: a substudy from RAP and BEAT (Radial Artery Patency and Bleeding, Efficacy, Adverse event) randomized multicenter trial. *Catheter Cardiovasc Interv*. 2018;92(5):844–851.
- Fech JC, Welsh R, Hegadoren K, Norris CM. Caring for the radial artery post-angiogram: a pilot study on a comparison of three methods of compression. *Eur J Cardiovasc Nurs*. 2012;11(1):44–50.
- Dai N, Xu D-c, Hou L, Peng W-h, Wei Y-d, Xu Y-W. A comparison of 2 devices for radial artery hemostasis after transradial coronary intervention. *J Cardiovasc Nurs*. 2015;30(3):192–196.
- Afshani SM, Eghtedari Salimi H, Adel SM, Ghribvand MM. Incidence of radial artery occlusion in radial angiography compared with snuffbox angiography. *Tehran Univer Med J*. 2021;79(6):451–458.
- Abbasi P. A different look at transradial angiography. *Iran J Cardiovasc Nurs*. 2016;5(2):66–71.
- Behzad C, Zakeri S, Vafaey H. An evaluation of the risk factors of coronary artery disease in patients undergoing coronary artery bypass graft surgery in Babol. *J Babol Univer Med Sci*. 2019;21(1):6–10.
- Golparvar M, Naddafnia H, Saghaei M. Evaluating the relationship between arterial blood pressure changes and indices of pulse oximetric plethysmography. *Anesth Analg*. 2002;95(6):1686–1690 table of contents.
- Lukács Krogager M, Skals RK, Appel EVR, Schnurr TM, Engelbrechtsen L, Have CT, et al. Hypertension genetic risk score is associated with burden of coronary heart disease among patients referred for coronary angiography. *PLoS One*. 2018;13(12):e0208645.
- Mohsenzadeh Y, Sayehmiri F, Kiani F, Sayehmiri K, Abdar Esfahani M, Mote-dayen M. Prevalence of total cholesterol in Iran: Systematic review and meta-analysis. *J Mazand Univer Med Sci*. 2015;25(131):181–195.
- Guo Y, Zhang W, Zhou Y, Zhao D, Zhou Z, Zhang H. Study of the relationship between cardiovascular risk factors and severity of coronary artery disease in patients underwent coronary angiography. *Zhonghua Xin Xue Guan Bing Za Zhi*. 2005;33(5):415–418.
- Tohidniya M-R, Jalalvandi M, Azizi Y, Moradi M, Mohebi S. Evaluation of the results of coronary arteries angiography and the related risk factors in the patients referred to Imam Ali Cardio Vascular Center, Kermanshah, 2013. *J Sabzevar Univer Med Sci*. 2018;24(6):37–43.
- Salehi E, Hagizadeh E, Alidoosti M. Evaluation risk factors of coronary artery disease through competing risk tree. *J Arak Univer Med Sci*. 2018;21(4):18–29.
- Sadeghian S, Behrang K, Gerdab P, Khademion S, Rostaie M. Investigating the activity of brain-behavioral systems and defensive mechanisms in patients with blood pressure and normal people. *Med J Mashhad Univer Med Sci*. 2019;61(1):125–132 supplment.
- Niknam Sarabi H, Farsi Z, Pishgooei SAH. The effect of flat angle on patient comfort after sheet removal after femoral angiography in patients referred to a selected military hospital. *Milit Car Sci*. 2020;7(3):215–224.
- Pouryousef F, Navidian A, Rafizadeh Ghahdarijani O, Yaghoobinia F. Comparing the effect of virtual reality and rhythmic breathing on the anxiety of the patients undergoing coronary angiography. *Intern Med Today*. 2020;27(1):2–17.
- Rodriguez CS, McMillan S, Yarandi H. Pain measurement in older adults with head and neck cancer and communication impairments. *Cancer Nurs*. 2004;27(6):425–433.
- LI H-y, LI X-x, MA D-d. Comparisons of Comfort Degree and Local Complications between Transradial Approach and Transfemoral Approach.
- Borzou R, Falegari GH, Torkaman B. Survey effect of rhythmic breathing on the intensity of pain in the post orthopedic surgery patients. *J Arak Univer Med Sci*. 2001;4(4):37–41.
- Seraji A, Vakilian K. The comparison between the effects of aromatherapy with lavender and reathing techniques on the reduction of labor pain. *Complem Med J*. 2011;1(1):34–41.
- Edris A, Gordin J, Sallam T, Wachsner R, Meymandi S, Traina M. Facilitated patent haemostasis after transradial catheterisation to reduce radial artery occlusion. *EuroInterv: J EuroPCR Collabor Work Gr Intervent Cardiol Eur Soc Cardiol*. 2015;11(7):765.
- Abdollahi AA, Mehranfarid S, Behnampour N, Kordnejad AM. Effect of positioning and early ambulation on coronary angiography complications: a randomized clinical trial. *J Car Sci*. 2015;4(2):125–134.
- Haq MAU, Nazir SA, Rashid M, Kwok CS, Mubashiruddin S, Alisiddiq Z, et al. Accelerated patent hemostasis using a procoagulant disk: a protocol designed to minimize the risk of radial artery occlusion following cardiac catheterization. *Cardiovasc Revascular Med*. 2019;20(2):137–142.
- Lavi S, Cheema A, Yadegari A, Israeli Z, Levi Y, Wall S, et al. Randomized trial of compression duration after transradial cardiac catheterization and intervention. *J Am Heart Assoc*. 2017;6(2):e005029.
- Mamas MA, Fraser DG, Ratib K, Fath-Ordoubadi F, El-Omar M, Nolan J, et al. Minimising radial injury: prevention is better than cure. *EuroInterv: J EuroPCR Collabor Work Gr Intervent Cardiol Eur Soc Cardiol*. 2014;10(7):824–832.
- Rashid M, Kwok CS, Pancholy S, Chugh S, Kedev SA, Bernat I, et al. Radial artery occlusion after transradial interventions: a systematic review and meta-analysis. *J Am Heart Assoc*. 2016;5(1):e002686.
- Sedighi F, Barkhordari Sharifabad M, Nasiriani K, Fallahzadeh H. The effect of bed angle on back pain, urinary retention and vascular complications after coronary angiography. *Iran J Cardiovasc Nurs*. 2018;7(3):40–49.
- Rezaei Adaryani M, Ahmadi F, Mohammadi I, Asghari JafarAbadi M, Azadi A. The assessment of changing position on blood pressure and heart rate after angiography. *Feyz J Kashan Univer Med Sci*. 2008;12(1):32–38.